The bony pelvis.

1. Sacrum
2. Ilium
3. Ischium
4. Pubic bone
5. Pubic symphysis
6. Acetabulum
7. Obturator foramen
8. Coccyx
9. Sacroiliac Joint

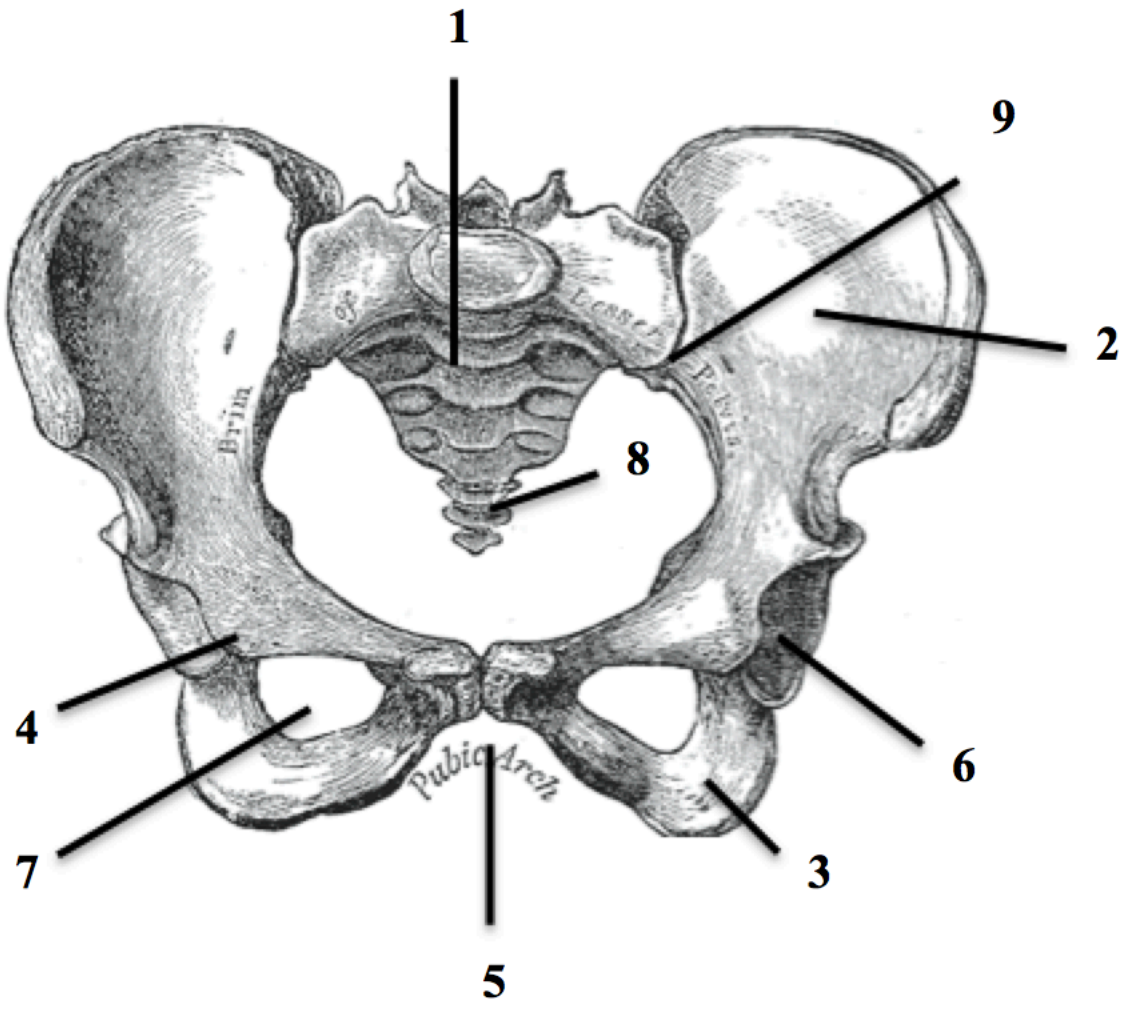

diagram used with permission from Gray's Anatomy